

View this article online at: patient.info/bones-joints-muscles/forearm-injuries-and-fractures-leaflet

# **Forearm Injuries and Fractures**

The forearm is the part of the arm between the elbow and the wrist. It has two bones: the radius and the ulna. It also has lots of tendons which make your arm and wrist move. The bones can be broken in a few different ways, and the tendons can get sore through certain activities. This leaflet will go through what happens if you break a bone in your forearm, or if you have a sprain of the soft tissue in your forearm.

### What are the bones in the forearm?

The forearm is pretty simple as it only has two bones in it: the radius and the ulna.

The radius is on the same side as your thumb, the ulna is on the side of your little finger. The bones actually touch each other down near your wrist, and also near your elbow. They can slide over each other so that your wrist can turn from facing up to facing down (like when you open a door handle).

Depending on the way you injure your forearm, you could break either the ulna (quite unusual), both bones (more likely) or just the radius (the most likely way to break a bone in your forearm).

# What soft tissue is there in the forearm?

Soft tissue generally means tendons and ligaments, although it is quite unusual to damage a ligament in your forearm. But problems with the tendons are quite common. Tendons are a bit like white rubber bands. In the forearm they make your wrist move up or down (like the movement you would do if bouncing a ball on the ground). They also make your fingers move.

### How are forearm bones broken?

In general the radius or ulna are broken by falling over and trying to break your fall with your hand.

If your palm is facing down to the ground then usually the radius bone will break and the bit nearest your wrist will be pushed upwards. This is called a 'Colles' fracture', named after Dr Colles who first described it in 1814. This pictures shows what a Colles' fracture looks like from the outside:

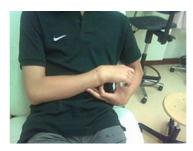

#### By Dsprenkels, CC BY-SA4.0, via Wikimedia Commons

A Colles' fracture doesn't necessarily need an operation. It can be manipulated back into position under local anaesthetic (a doctor can inject numbing medicine into your arm so it doesn't hurt, then move the bones back into position), then put into a plaster cast for about six weeks.

The opposite of this is if you fall but your wrist is bent over (or 'flexed') and you land on the back of your hand. This is called a Smith's fracture (named after a Dr Smith, also from the 1800s). This is generally more serious than Colles' fracture and often needs an operation to fix it with metal. It is not as common as a Colles' fracture.

The smaller bone in the forearm, the ulna, can also get broken. If it does break it's usually in a fall when the radius gets broken too. It is unusual to break the ulna by itself - perhaps by putting your arm up in defence if someone hits you with something.

If you are in late middle-age or older and sustain one of these broken bones, it is sometimes worth seeing if you have 'thinning' of the bones (osteoporosis).

# What about forearm fractures in children?

Children generally break a bone in their forearm from falling over and putting their hand out to stop themselves. So children usually get a Colles' fracture. Thankfully children's bones in the forearm are much better at healing than adult bones, so an operation is rarely needed. Rather, the bones can be pulled back into place while the child is under an anaesthetic (this is called a manipulation under anaesthesia (MUA).

Often a child's forearm bone doesn't break fully but just gets distorted at the surface. This is called a 'greenstick' fracture and doesn't need an operation: it heals in a plaster cast. This X-ray shows a greenstick fracture at the white arrow: just a small bulge of the edge of the bone, rather than a break all the way across:

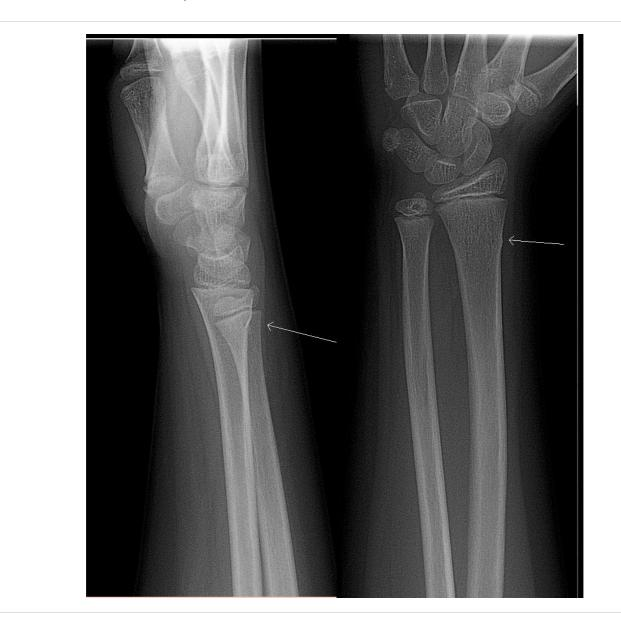

#### By Lucien Monfils (Own work), CC BY-SA 3.0, via Wikimedia Commons

### How long do forearm fractures take to heal?

In general, bones take three months to heal but 90% of that healing takes place in the first six weeks. That's why usually with a forearm fracture you are in a plaster cast for six weeks. In children their bones heal even faster.

# Can I do anything to help my forearm fracture heal quicker?

- Don't smoke! Or if you do smoke, try to give up even if its only temporarily. Smoking stops bones healing.
- Eat healthily: your bones need nutrients to heal.
- Try not to take too much ibuprofen, or other non-steroidal anti-inflammatories: they can slow down the healing process in bones.

## What soft tissue injuries can happen in the forearm?

Generally problems with soft tissue (things that aren't bones) involve the tendons in the forearm. They usually result from overuse of your wrist or elbow. 'Tennis elbow' (the medical term is lateral epicondylitis) occurs when the tendons on the outside surface of the elbow get inflamed and sore. Similarly, tendons on the inside surface of your elbow can get sore too: this is called 'golfer's elbow' (or medial epicondylitis in medical terms).

Generally the treatment for tendon problems is to rest your wrist and forearm and try to stop doing whatever movement is causing the problem in the first place. Physiotherapy can help, or wearing wrist or elbow supports.

This picture shows where the pain is felt, on the outside of the elbow, in tennis elbow:

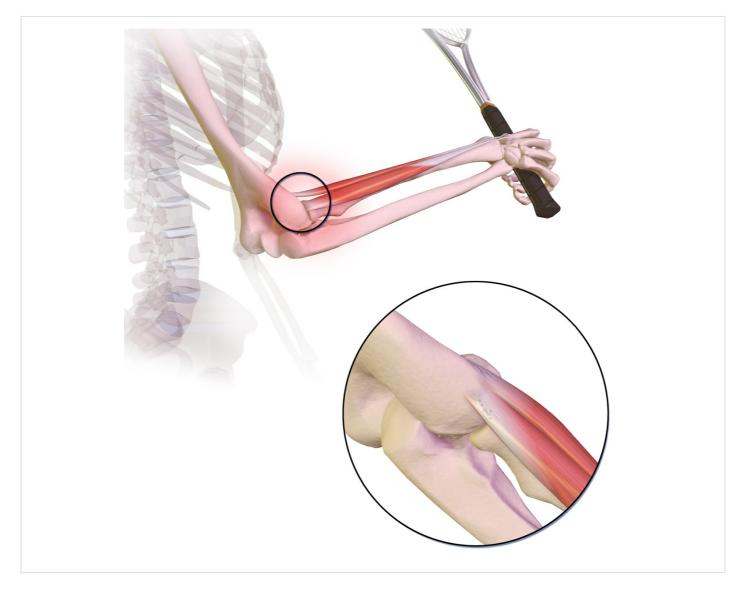

#### By BruceBlaus, CC BY-SA 4.0, via Wikimedia Commons

The following picture shows where the pain is felt, on the inside of the elbow, in golfer's elbow:

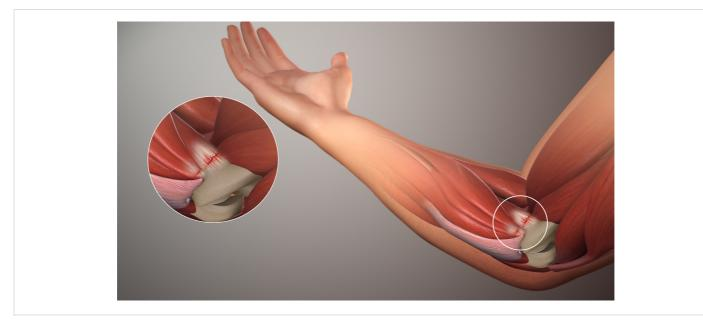

#### By www.scientificanimations.com, CC BY-SA 4.0, via Wikimedia Commons

Because the tendons in the forearm also move your fingers, you can get tendinopathy in your forearm if you are overusing your fingers. For example, if you do a lot of typing but aren't holding your hands in the right position, you might actually feel pain in your forearms (not your fingers).

### Further reading & references

- Black WS, Becker JA; Common forearm fractures in adults. Am Fam Physician. 2009 Nov 15;80(10):1096-102.
- Wheeless' Textbook of Orthopaedics; Pediatric Both Bone Forearm Fractures. Duke Orthopaedics. Cited from textbook online October 2007

**Disclaimer:** This article is for information only and should not be used for the diagnosis or treatment of medical conditions. Egton Medical Information Systems Limited has used all reasonable care in compiling the information but makes no warranty as to its accuracy. Consult a doctor or other healthcare professional for diagnosis and treatment of medical conditions. For details see our conditions.

Last updated by: Dr Colin Tidy	Peer reviewed by: Dr Laurence Knott		
Last updated: 21/07/2021	Next review date: 20/07/2026	Document ID: 29476 (v2)	

View this article online at: patient.info/bones-joints-muscles/forearm-injuries-and-fractures-leaflet

Discuss Forearm Injuries and Fractures and find more trusted resources at Patient.

#### Patient Access

Book appointments, order repeat prescriptions and view your medical record online

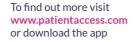



© Egton Medical Information Systems Limited - All rights reserved.